AP View of the Adult Shoulder



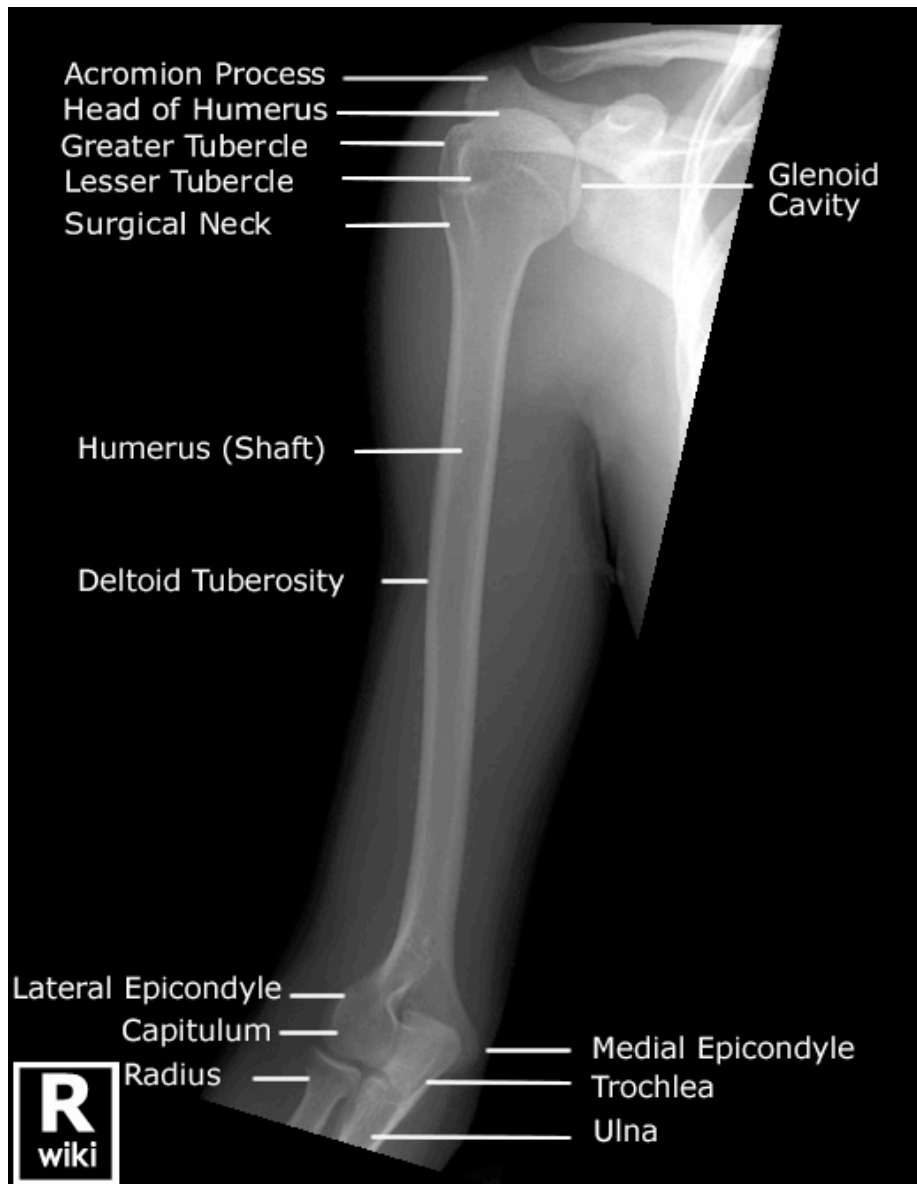

AP View of the Adult Humerus



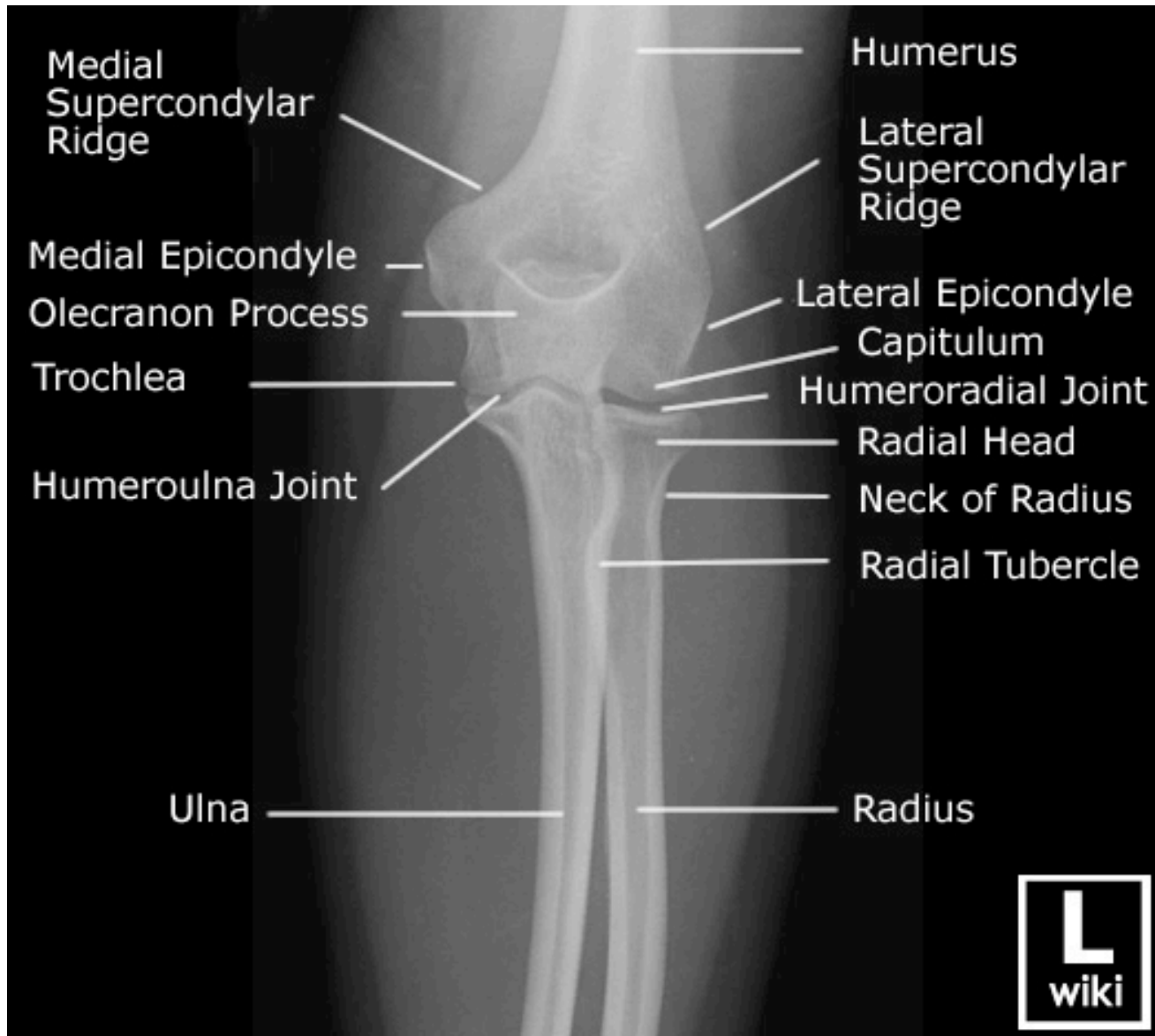

AP View of the Adult Elbow



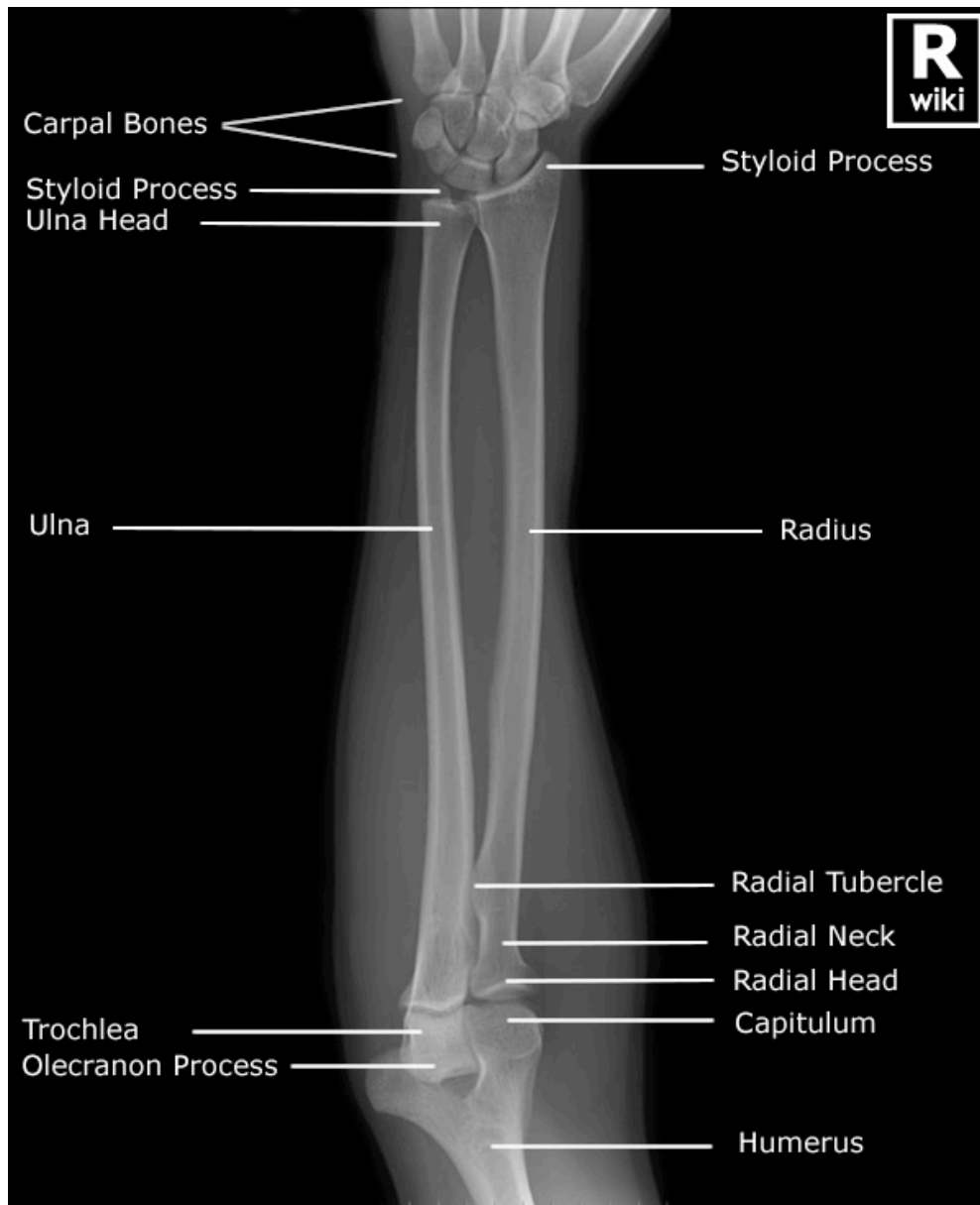

AP View of the Adult Forearm



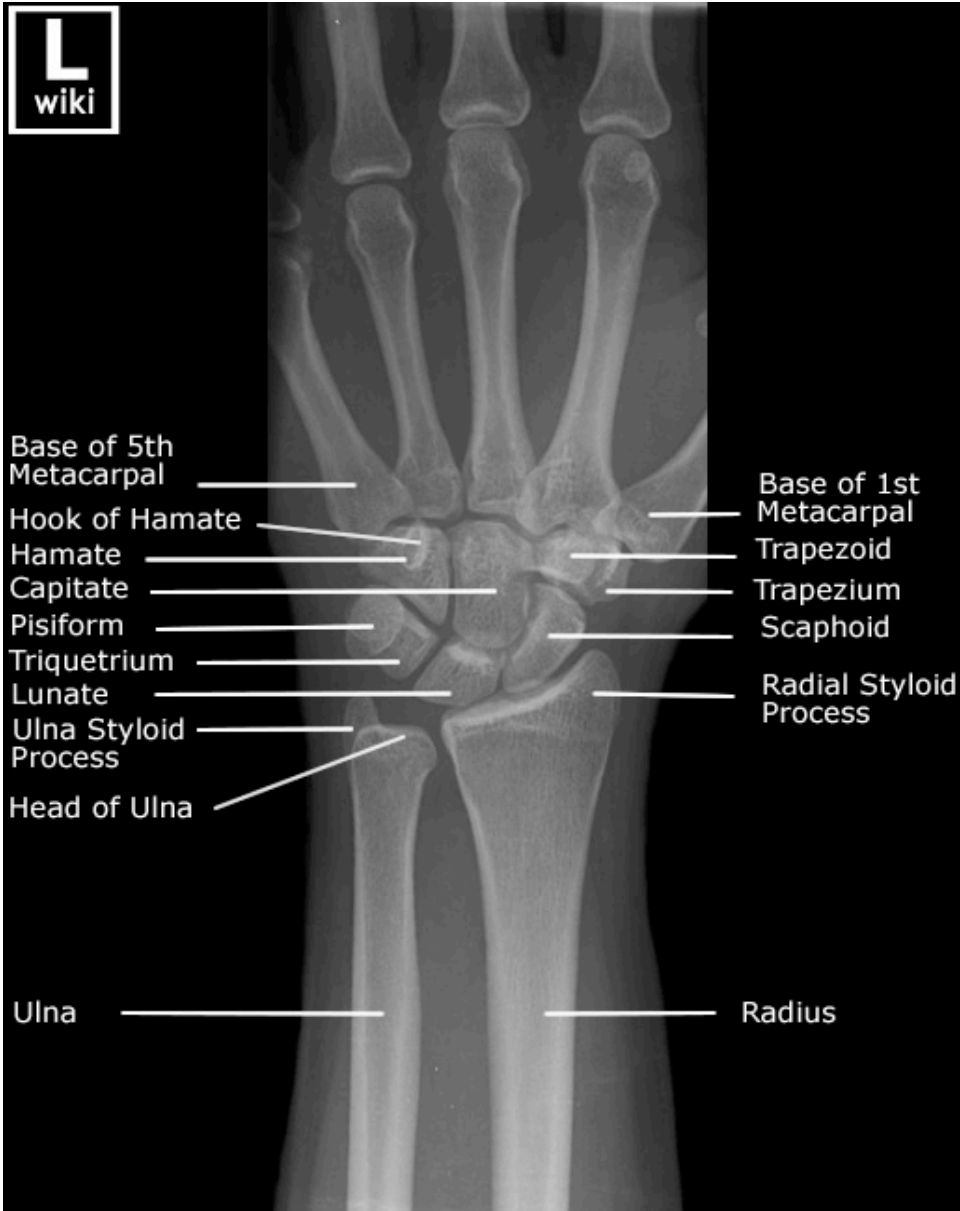

AP View of the Adult Wrist



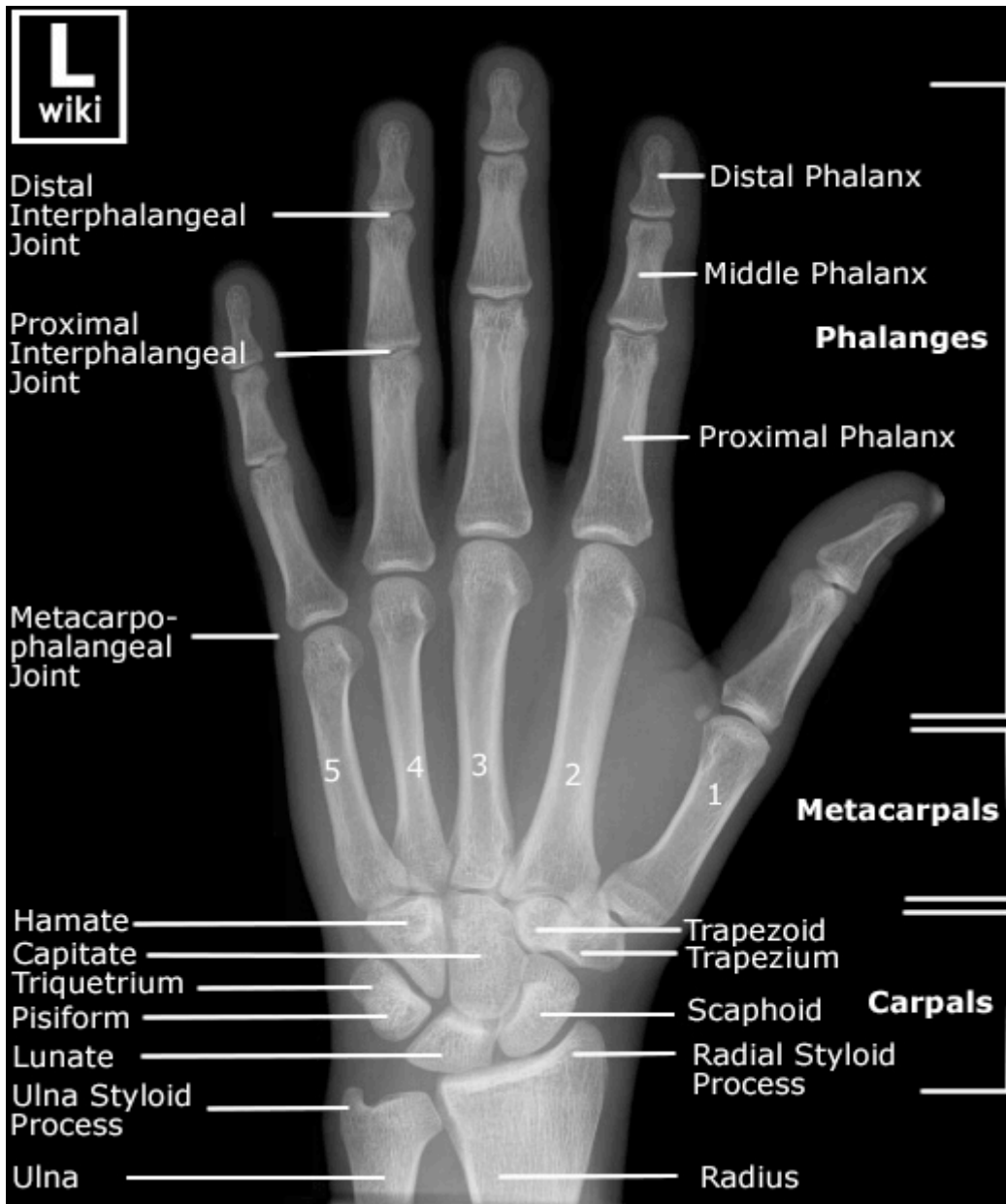

AP View of the Adult Hand